Microchip 1

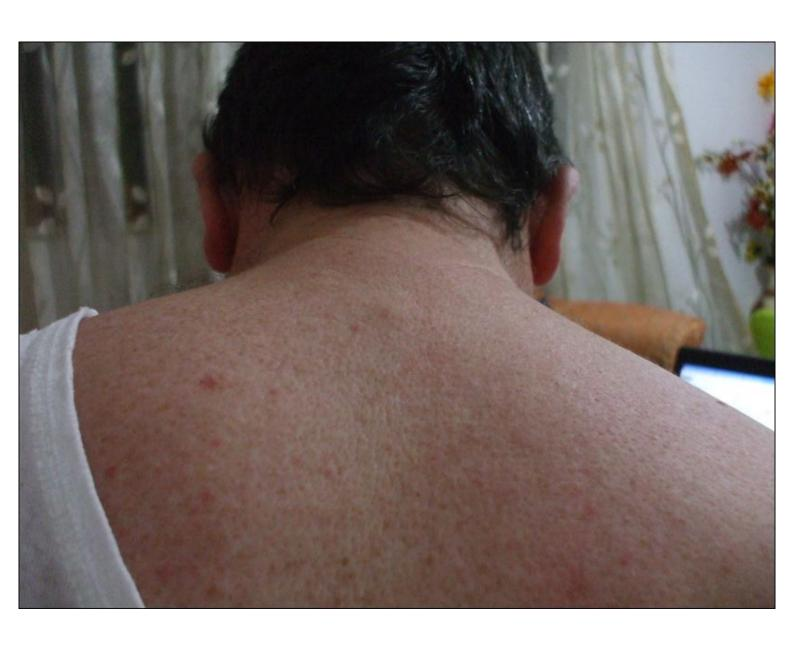

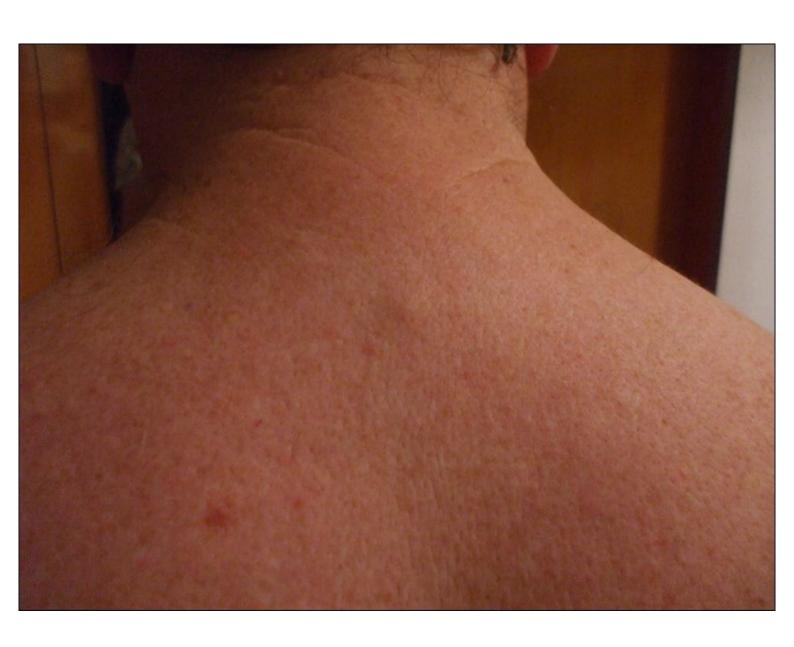

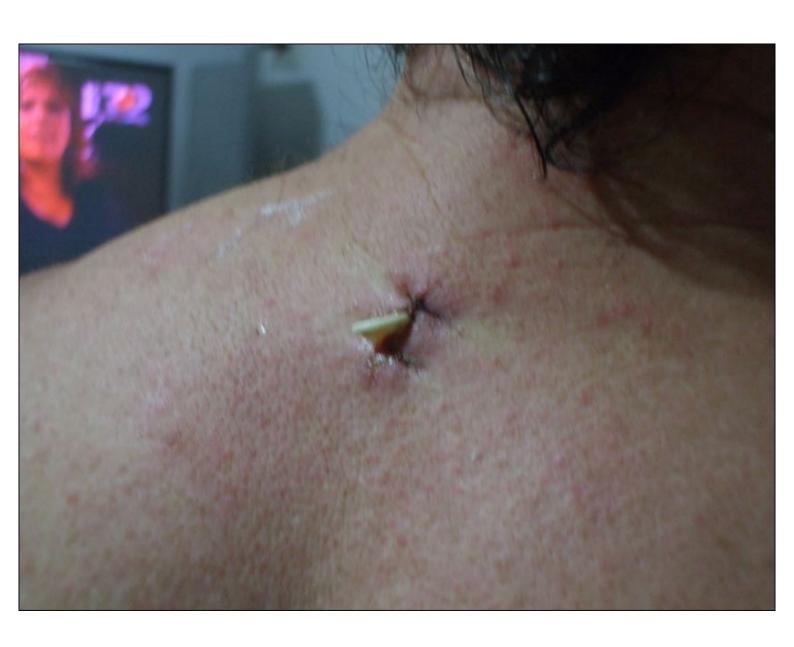

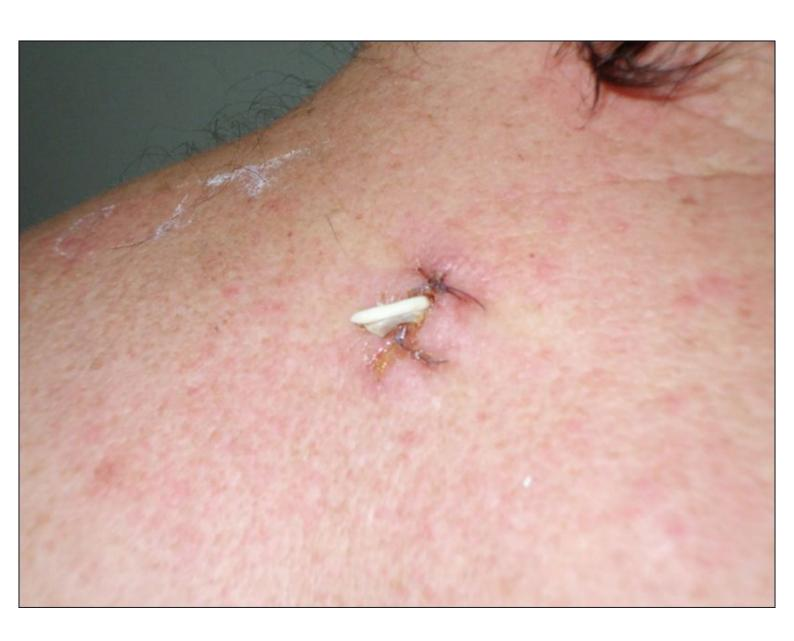

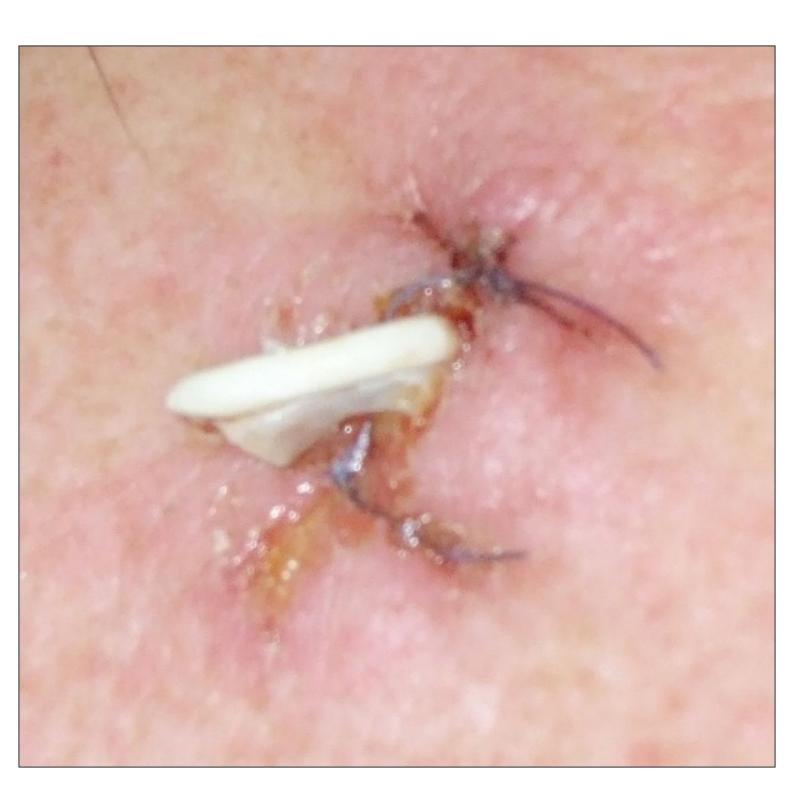



REGIONAL HOSPITAL OF VLORE DIPARTMENT OF SURGERY



EXIT PERMIT

Name, surname

Address

hospitalized in the Hospital on

diagnosis

has gone on

consultation

N.1605 of register

PETRIT DEMO

VLORE

24.08.2009

Extraneous body in the superior cervical zone

24.08.2009

Superior extraneous body was extracted

with the environmental tissue.

DOCTOR

Besnik ELEZI Signature

DIPARTMENT RESPONSIBLE

K.BISHOLLA signature

HOSPITAL STATISTIC -seal-

REPUBLIC OF ALBANIA CHAMBER OF VLORA NOTARY NOTARY JETMIRA VERAJ

Vlora, on 2/2009

TRANSLATION CERTIFICATE

I, undersigned JETMIRA VERAL, in quality of Notary, registered in Vlora Chamber of Notary, verify that this document is translated exactly in English language from the Albanian language.

NOTARY

JETMIRA VERAJ

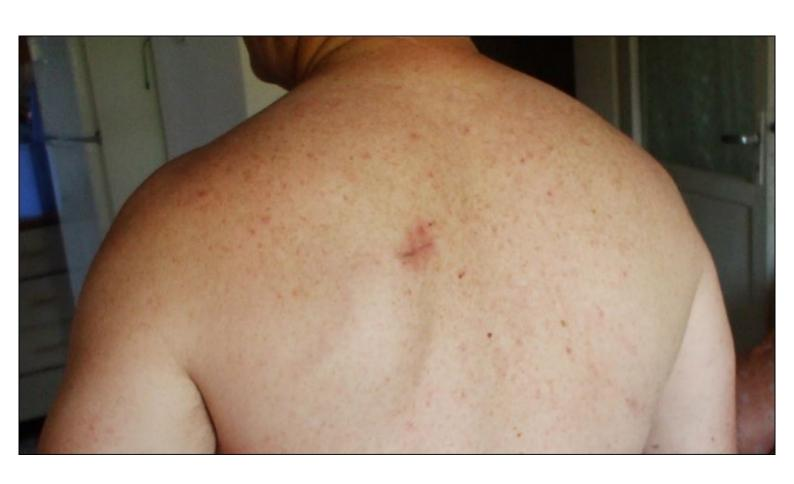

Microchip 2

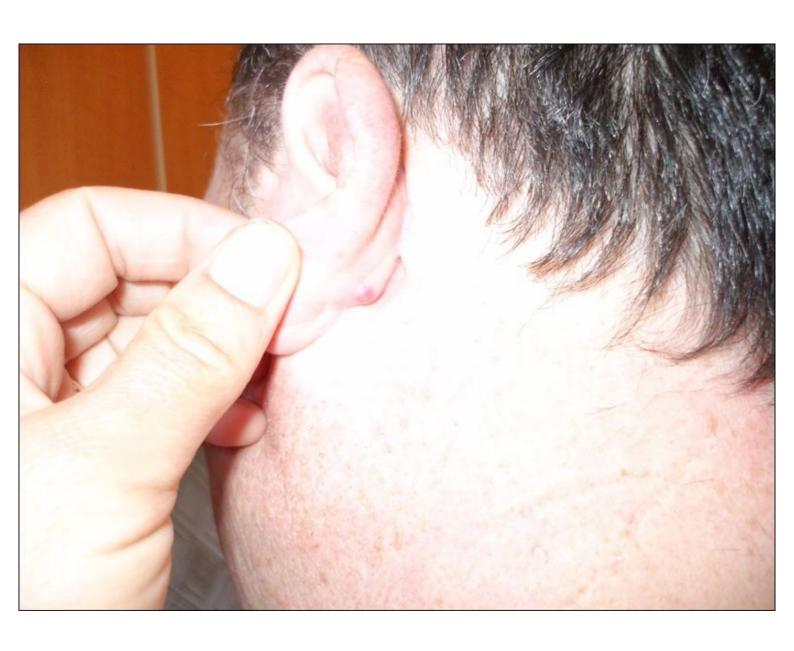

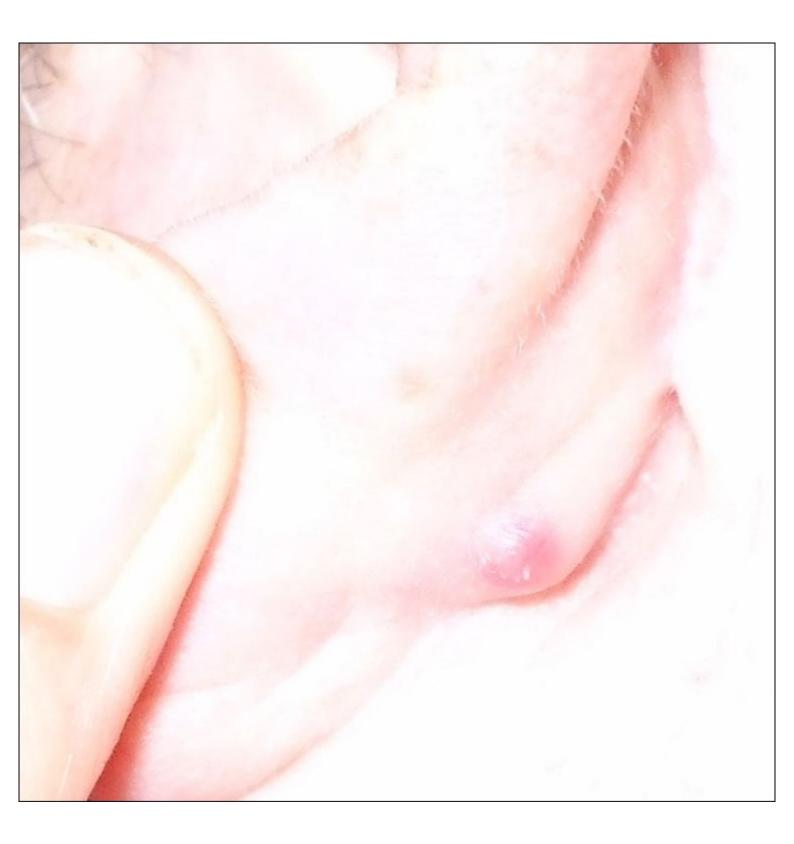

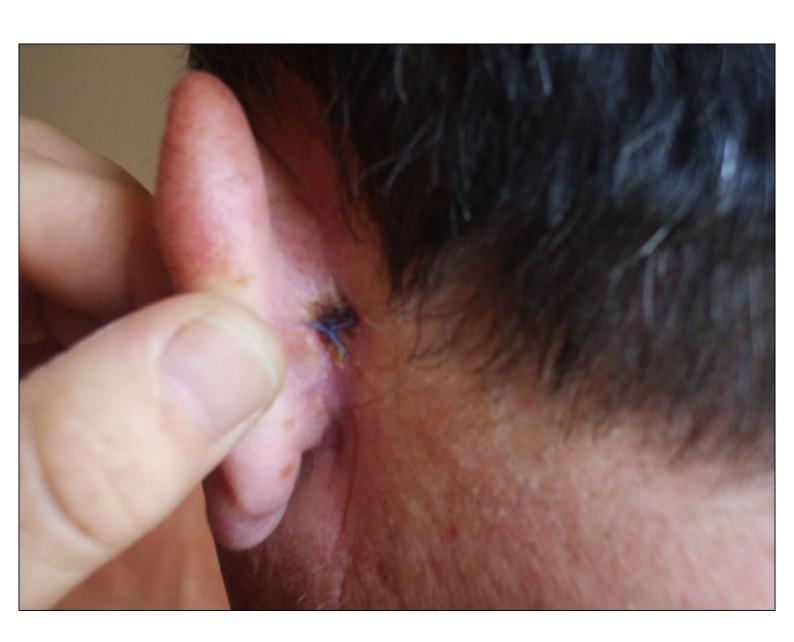

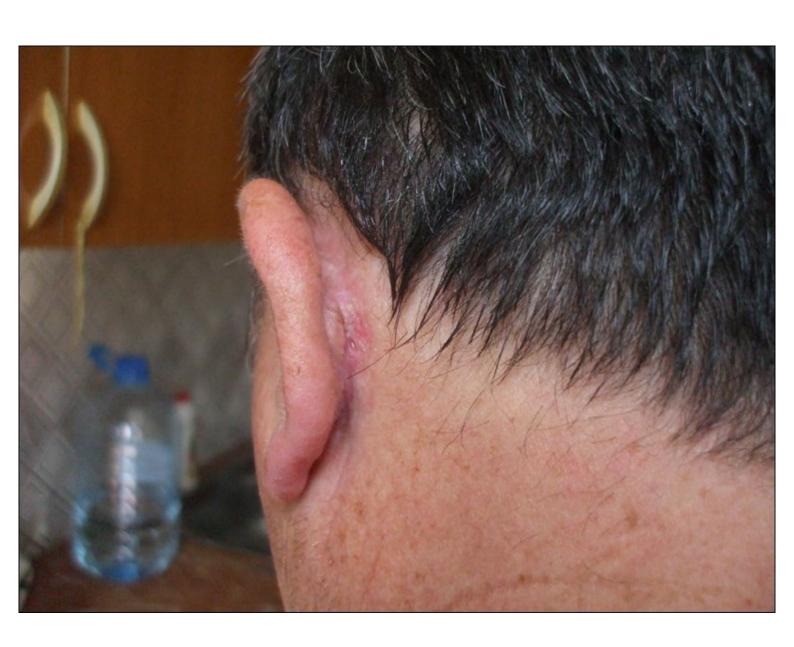



Republic of Albania Regional Hospital of Vlora Service of Surgery



PULLE TAKSE

CASE RECORD ACCOMPAGNATORY

Direction of Regional Hospital File of Hospital of Vlore

orn on 20.11.1960 pr	DEMO, paternity Feruk ofession: unemployed	
sident in Vlore	tion of Dr	_ directly in the Regional
covery by recommendation	doll of Di.	-
ospital of Vlore.		
ith diagnosisospitalised with diurnal b	riofcase	
mer that and halofonco Nr 1	UP trum (1/.(Ip.Z010 db to)	07.06.2010
Ith diagnosis extraneous	body in retroduriculum sin	istra region.
Managene		
	ne has been submitted to ch	nirurgical intervent and
he following treatments	extraction of extraneous pie	eces- some thin filaments
Complementary analysis:		
Blood : Normal		
Jrine: Normal Ez. Rotgen Normal .		
Other: N/A .		
Biopsy:	steer of the second	
Up to the		ho ambulatory care daily.
Op to the	dismissed and continues to econd the request of interest Director	steu.
Up to the	dismissed and continues to econd the request of interest Director	steu.
Recommendations: He is seleased the present selease	Director REPUBLIC OF ALBANIA CHAMBER OF VLORA NOTARY JETMIRA VERAL	Responsible of Service
Recommendations: He is seleased the present selease	Director REPUBLIC OF ALBANIA CHAMBER OF VLORA NOTARY JETMIRA VERAL	Responsible of Service
Op to the	Director REPUBLIC OF ALBANIA CHAMBER OF VLORA NOTARY JETMIRA VERAL	Responsible of Service
Recommendations: He is is released the present so Care Physician Dott. Besnik ELEZI Signature, seal	Director REPUBLIC OF ALBANIA CHAMBER OF VLORA NOTARY JETMIRA VERA TRANSPATION CERTIFICA	Responsible of Service
Recommendations: He is is released the present set is released the present set is care Physician Dott. Besnik ELEZI Signature, seal	Director REPUBLIC OF ALBANIA CHAMBER OF VLORA NOTARY JETMIRA VERA TRANSLATION CERTIFICA	Responsible of Service Responsible of Service RY Vlora, on 2078/201
Recommendations: He is Is released the present set Care Physician Dott. Besnik ELEZI Signature, seal	Director REPUBLIC OF ALBANIA CHAMBER OF VLORA NOTA NOTARY JETMIRA VERA TRANSLATION CERTIFICA ERAJ, in quality of Notary, regiranslated exactly in English languages.	Responsible of Service RY Vlora, on 2028/201 TE stered in Vlora Chamber of Notar lage from the Albanian language
Recommendations: He is Is released the present set Care Physician Dott. Besnik ELEZI Signature, seal	Director REPUBLIC OF ALBANIA CHAMBER OF VLORA NOTARY JETMIRA VERA TRANSLATION CERTIFICA	Responsible of Service RY Vlora, on 2028/201 TE stered in Vlora Chamber of Notar lage from the Albanian language
Recommendations: He is Is released the present set Care Physician Dott. Besnik ELEZI Signature, seal	Director REPUBLIC OF ALBANIA CHAMBER OF VLORA NOTA NOTARY JETMIRA VERA TRANSLATION CERTIFICA ERAJ, in quality of Notary, regiranslated exactly in English languages.	Responsible of Service RY Vlora, on 2028/201 TE stered in Vlora Chamber of Notar lage from the Albanian language
Recommendations: He is Is released the present set Care Physician Dott. Besnik ELEZI Signature, seal	Director REPUBLIC OF ALBANIA CHAMBER OF VLORA NOTA NOTARY JETMIRA VERA TRANSLATION CERTIFICA ERAJ, in quality of Notary, regiranslated exactly in English languages.	Responsible of Service RY Vlora, on 2028/201 TE stered in Vlora Chamber of Notar lage from the Albanian language

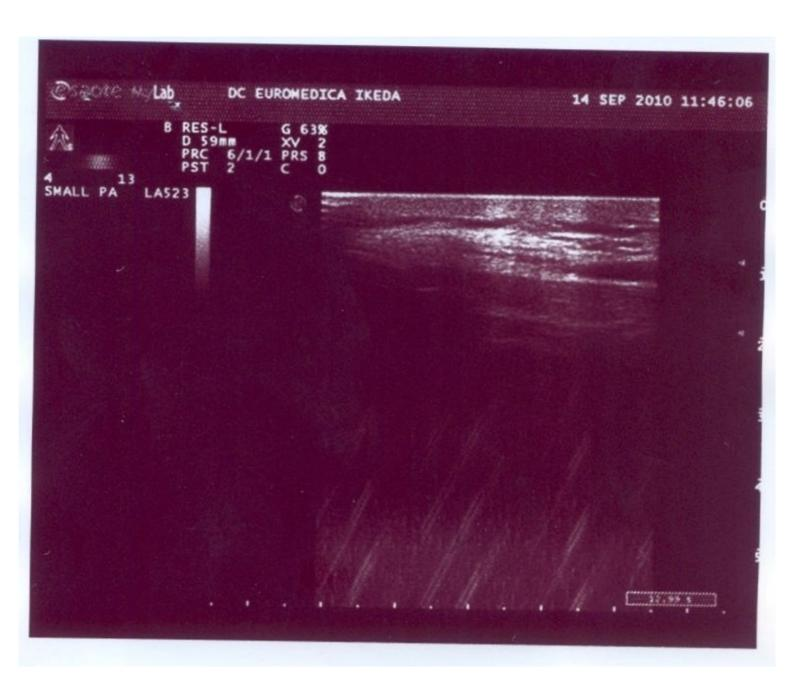

ESACTE My Lab DC EUROMEDICA IKEDA 14 SEP 2010 11:45:51

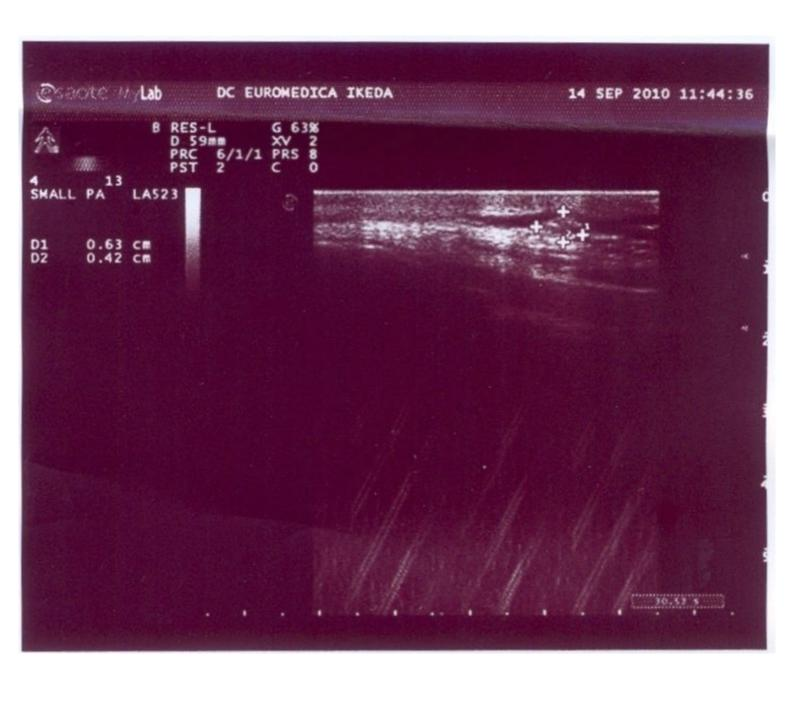

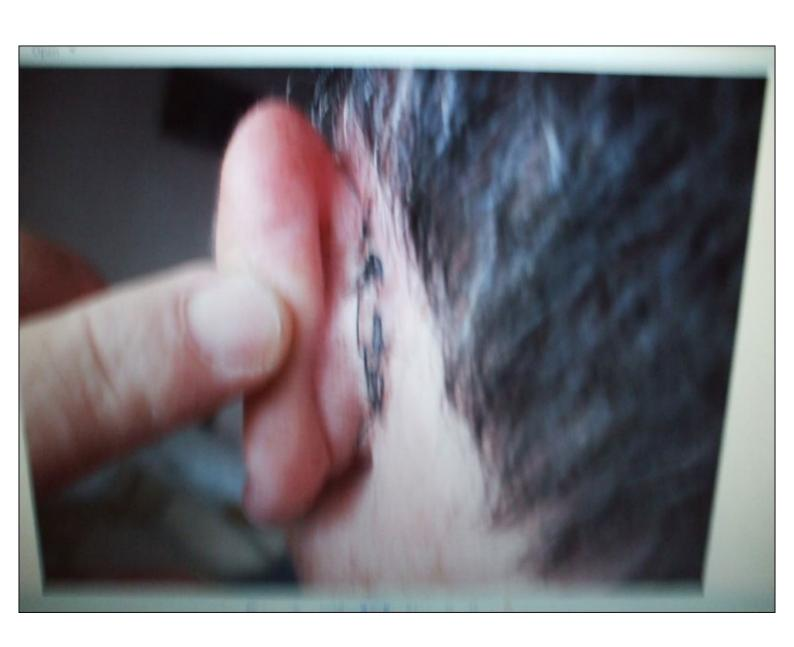

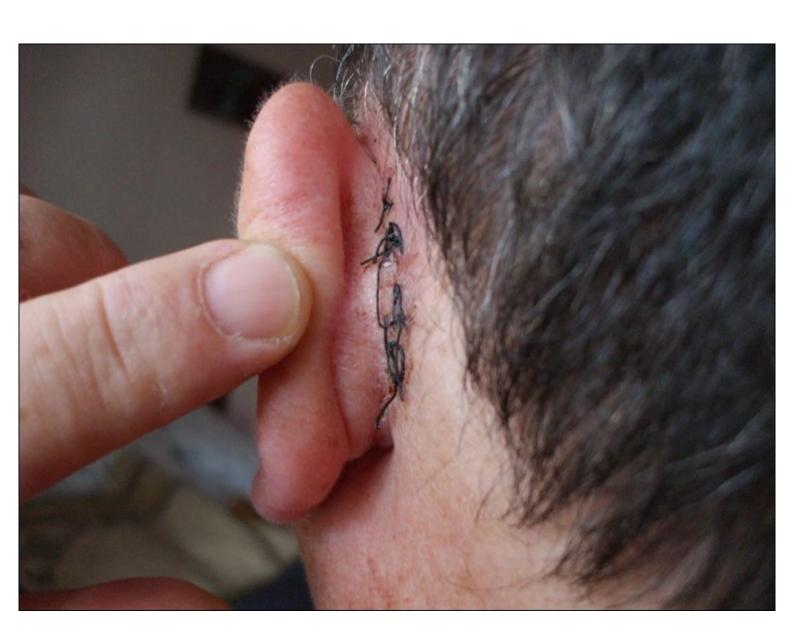

Medical Center "Ikeda"

Date: September 14.2010

Name/Surname: Petrit Demo

Echo Mono -Bi Dimensional Doppler Colour of soft tissues

Conclusion: At the retroaurikular subcutan is highlight a formation hiperkogen heterogenic at dimensions 0.6×0.5 cm (probably foreign troupe).

Examinant doctor Dr.Shuaip Beqiri seal

> REPUBLIC OF ALBANIA NOTARY OFFICE VLORA

Vlora on April 12, 2011 Repertory No. 379

AUTHENTICATION OF TRANSLATION

I, the undersigned ARJAN XHAFERLLARI, Notary Agent of Vlora certify that this document is translated exactly from Albanian into English .-----

ARJAN XHAFERLLARI

Vlore, me 11/04/2011

Repertori N. 379

REPUBLIKA E SHQIPERISE DHOMA E NOTEREVE

VLORE



VERTETIM PERKTHIMI

Une i nenshkruari ARJAN XHAFERLLARI, Noter i rrethit Vlore, vertetoj se, dokumenti i mesiperm eshte perkthyer sakte ne anglisht prej origjinalit ne shqip._____

ARJAN XHAFERLLARI





It is issued the present with request of interested.

The patient is submitted to excisions under local anaesthesia. (lobotomy 2%) in dextral et sinister retroarticularis regions, as from topographic description in Echography.

As results in the chirurgic operation register and the permission of the patient the operations are the follows:

register number
355
305
295

On 24.05.2011

Doctor / Leonard LIKAJ /signature, seal

REPUBLIC OF ALBANIA CHAMBER OF VLORA NOTARY NOTARY JETMIRA VERAJ

Repertory Nr. 1271

Vlora, on 3/ / 5/2011

TRANSLATION CERTIFICATE

I, undersigned **JETMIRA VERAJ**, in quality of Notary, registered in Vlora Chamber of Notary, verify that this document is translated exactly in English language from the Albanian language.

NOTARY

JETMIRA VERAJ

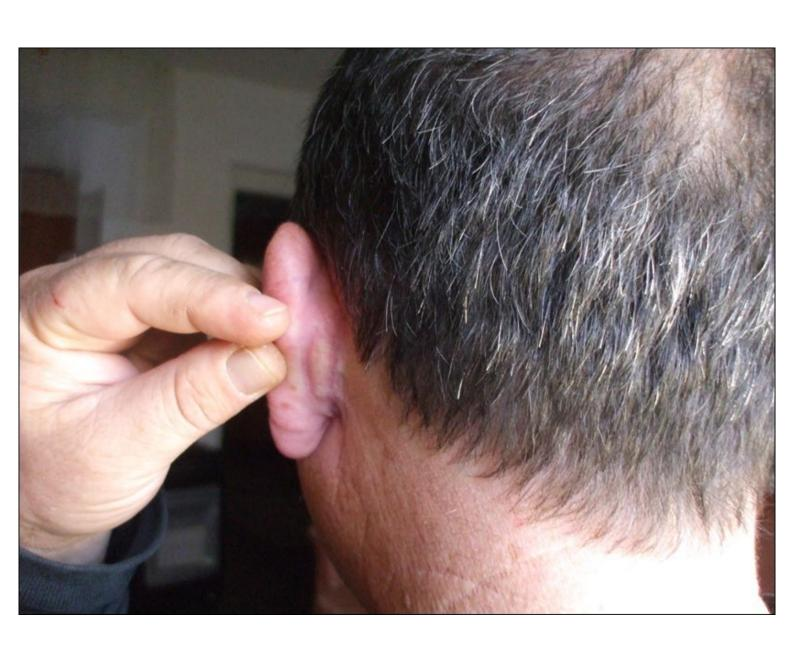

Microchip 4

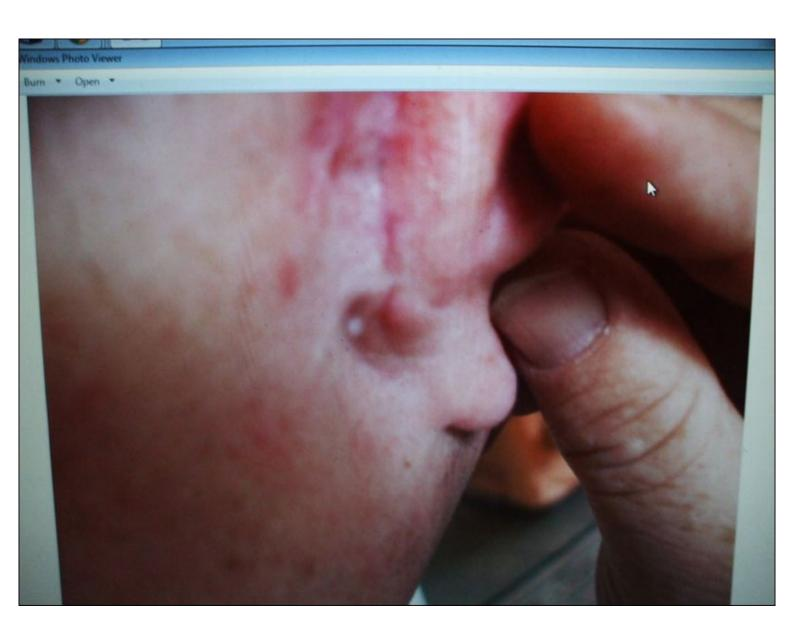

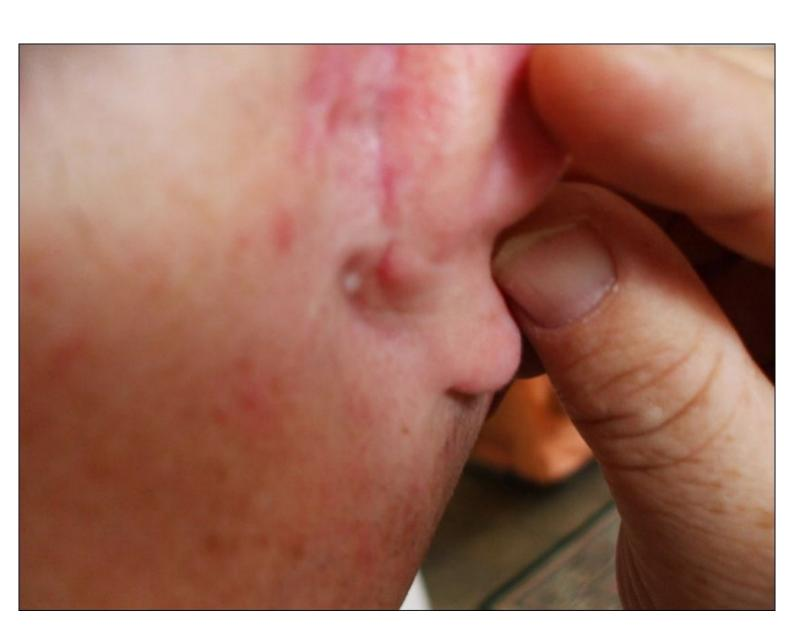

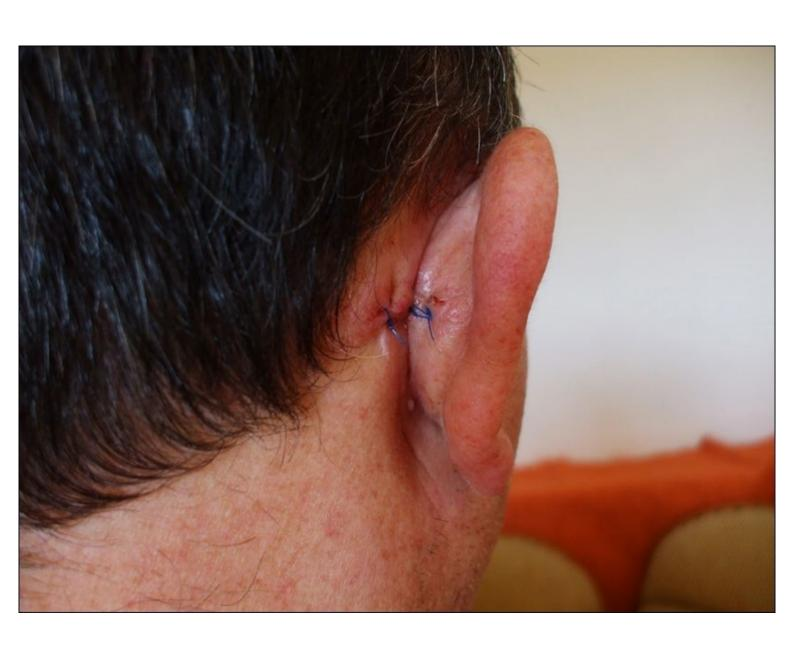

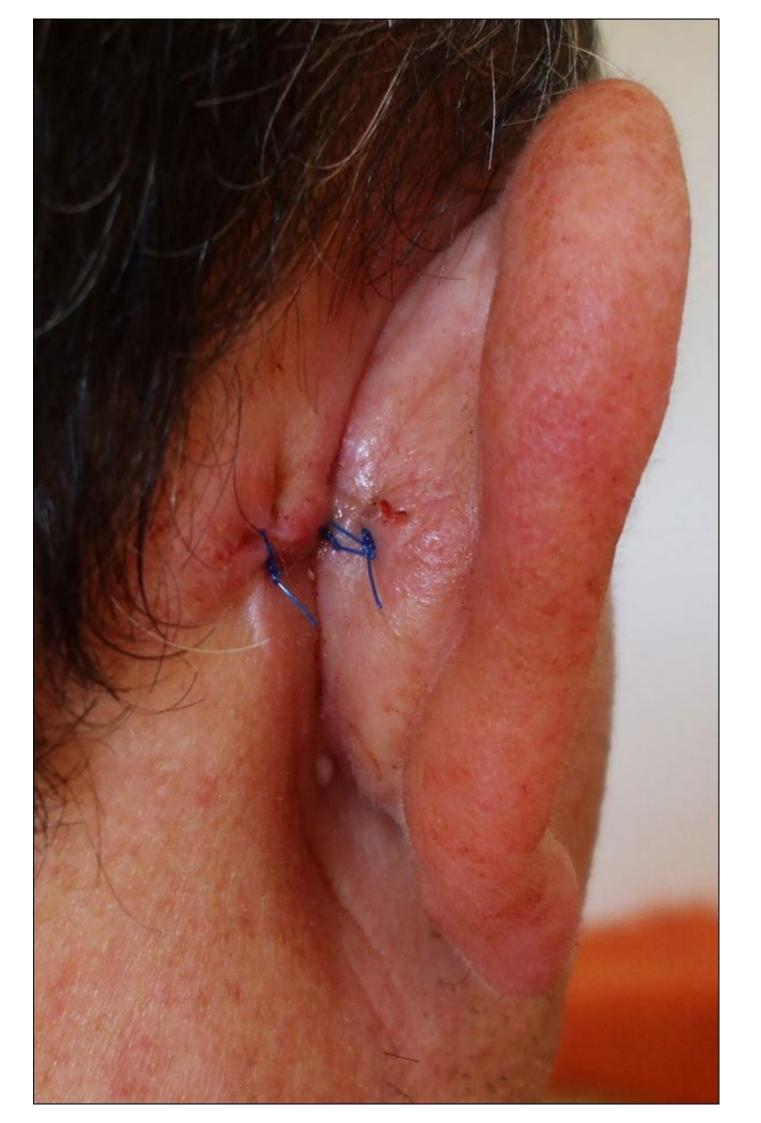

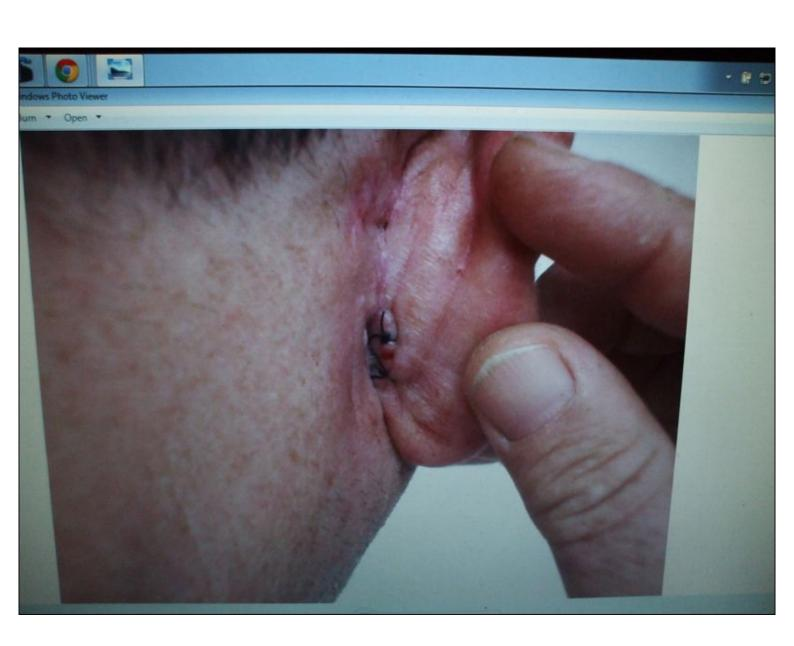

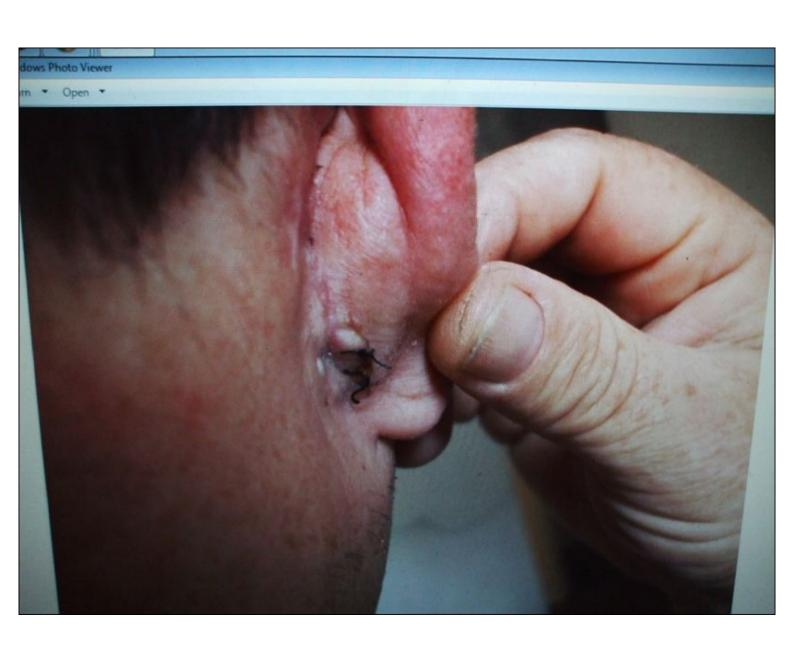

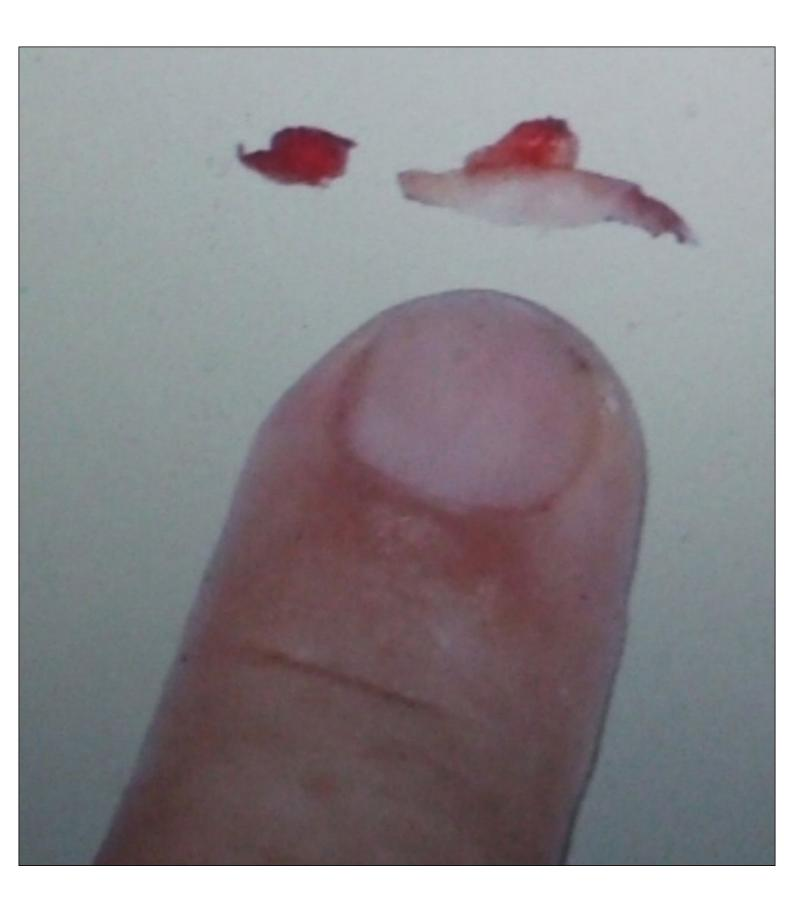

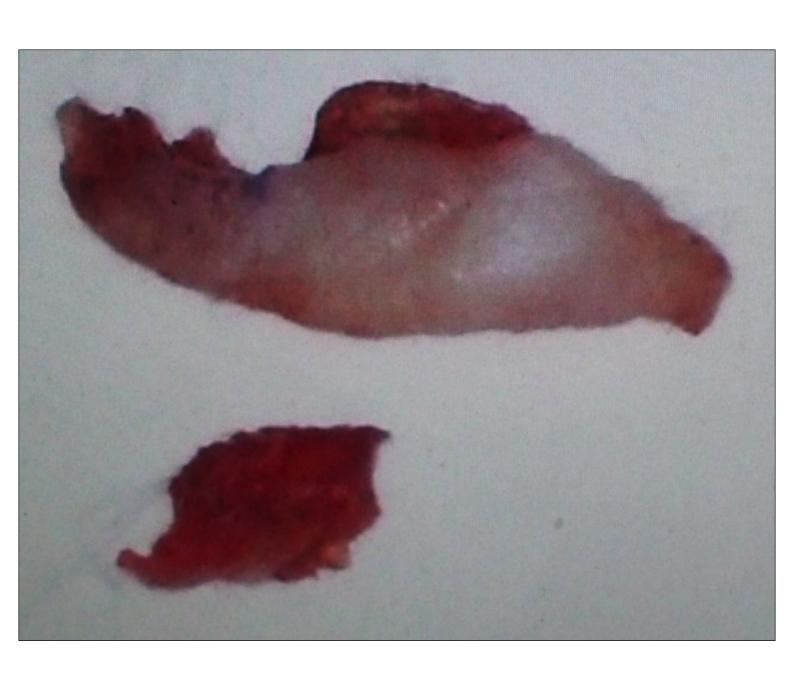

In December 2011 microchip 4 was analyzed by a specialist of histology and by Dr Anna Fubini who made the following pictures:

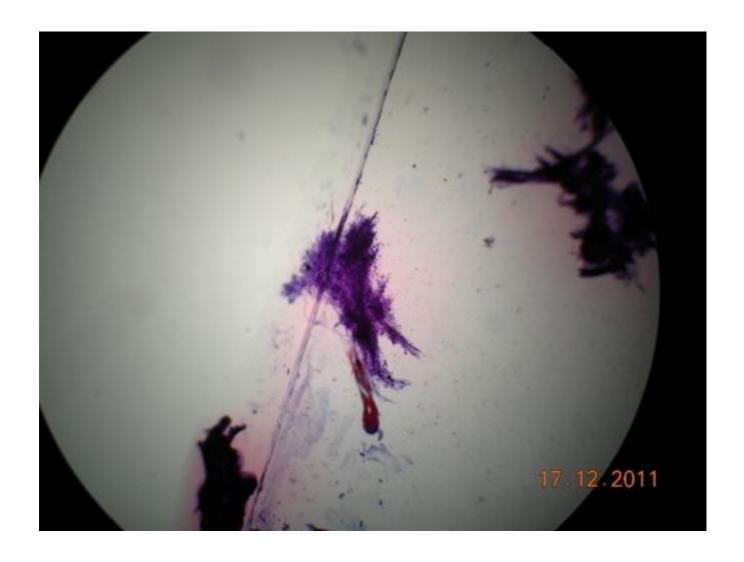

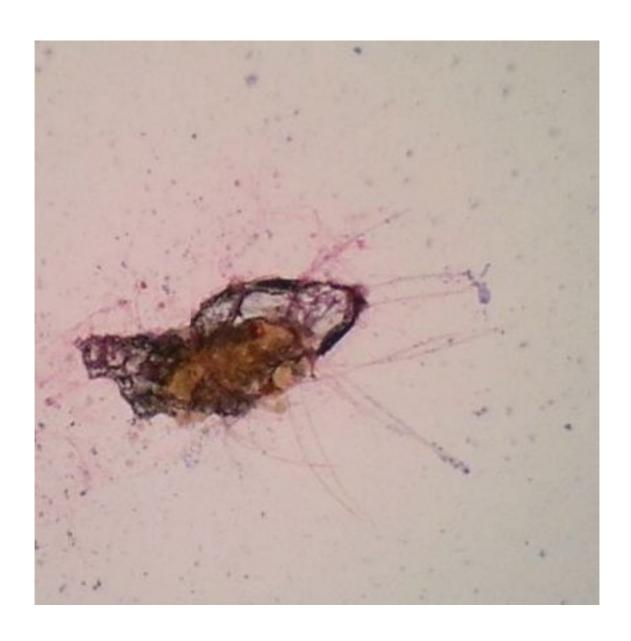

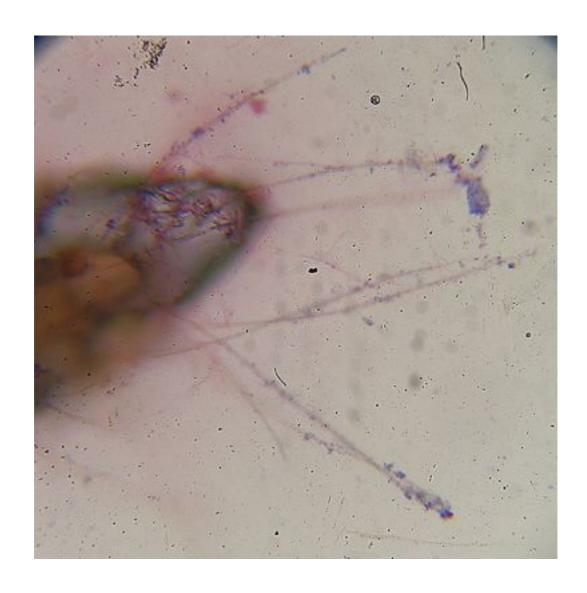

Ultrasound images







